CERVICAL SPINE



"Where does it hurt?"

Cervical Spine

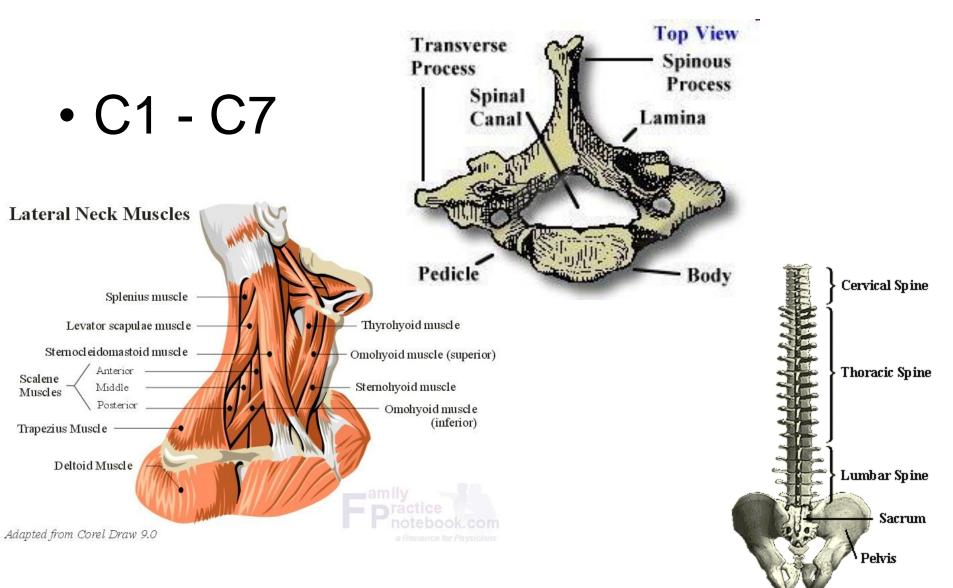

Posterior (Rear) View

Atlas and Axis

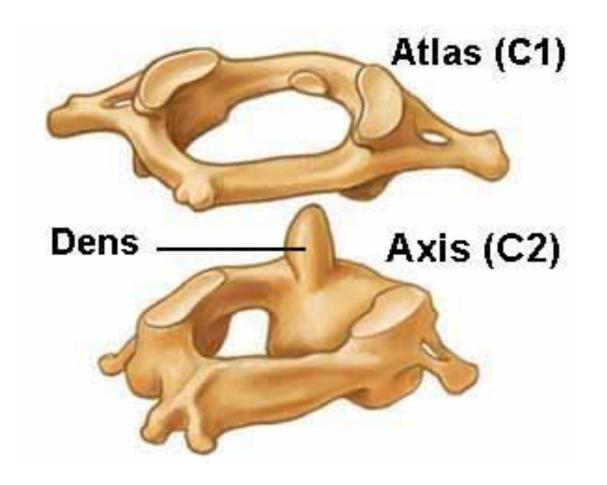

Ligamentous Anatomy

- Anterior longitudinal ligament
 - Reinforces anterior discs, limits extension

Posterior longitudinal ligament

- Reinforces posterior discs, limits flexion

Ligamentum nuchae = supraspinous ligament

- Thicker than in thoracic/lumbar regions
- Limits flexion

Interspinous/intertransverse ligaments

- Limit flexion and rotation/limits lateral flexion

Ligamentum flavum

- Attach lamina of one vertebrae to another, reinforces articular facets
- Limits flexion and rotation

Ligamentous Anatomy

- a = ligamentum flavum
- b = interspinous ligaments
- c = supraspinous ligament



- Palpable C7
- Anterior Curvature

 Shock absorption
- Ligaments
 - Ligamentum Nuchae
 - "Whiplash"
- Vertebral Arteries

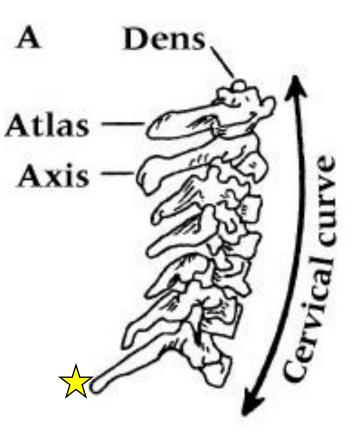

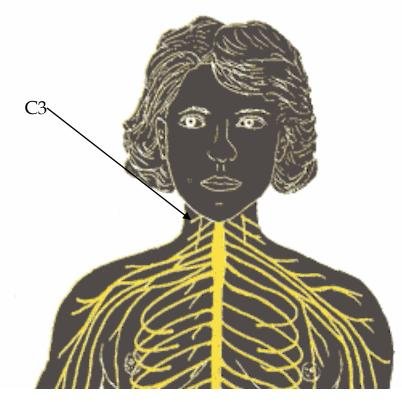

- Spinal Nerves
 - C1-T1
 - Cervical Plexus
 - C1-C4
 - C4 Phrenic Nerve Breathing
 - Brachial Plexus
 - C5-T1

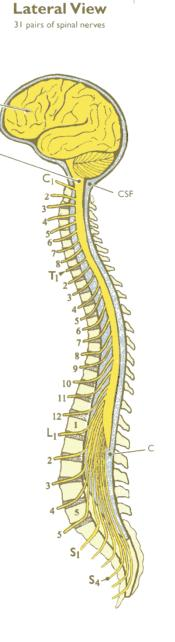

Dermatomes

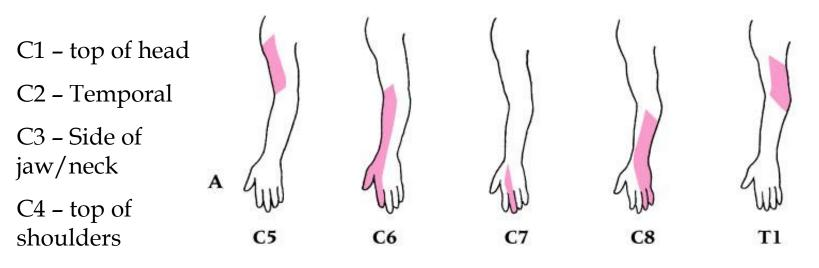

Myotomes

- C1-2 Neck Flexion
- C3 Lateral Neck Flexion
- C4 Shoulder Elevation

C5 – Abduction

- C6 Elbow Flexion/Wrist Extension
- C7 Elbow Extension/Wrist Flexion
- C8 Finger Flexion
- T1 Finger Abduction

Brachial Plexus

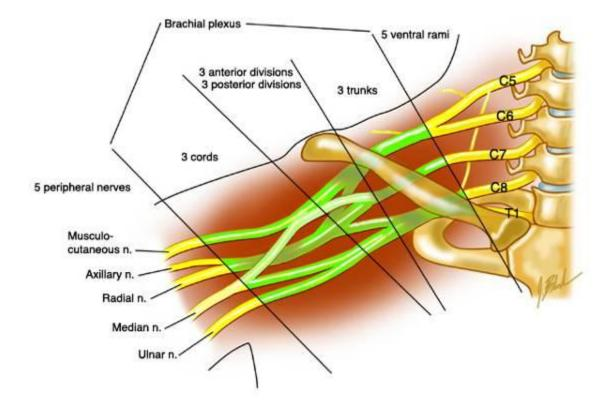

Brachial Plexus

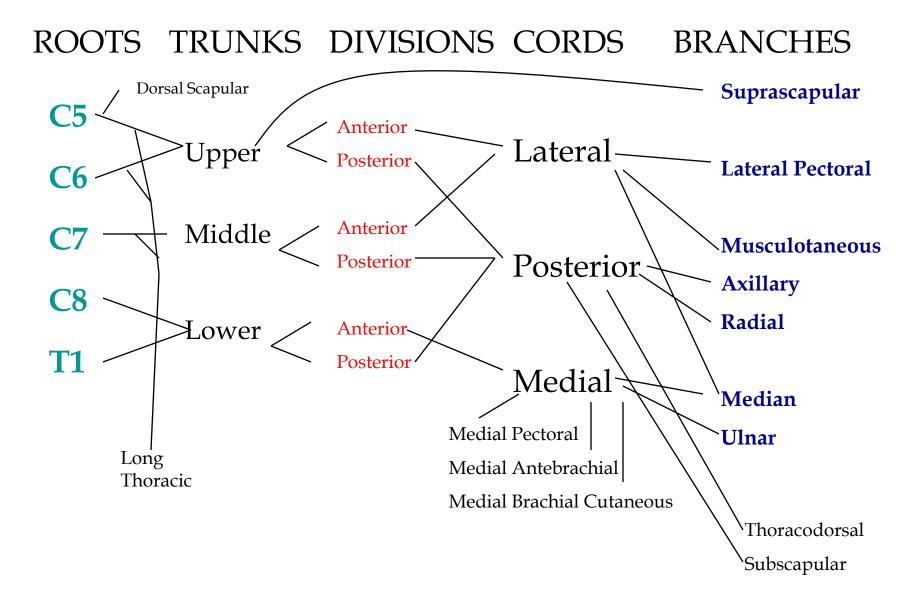

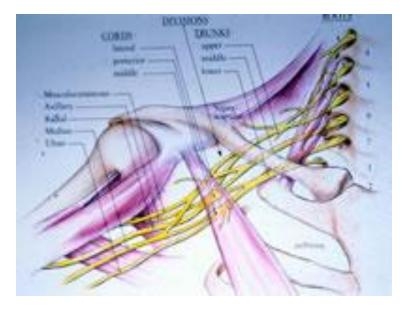

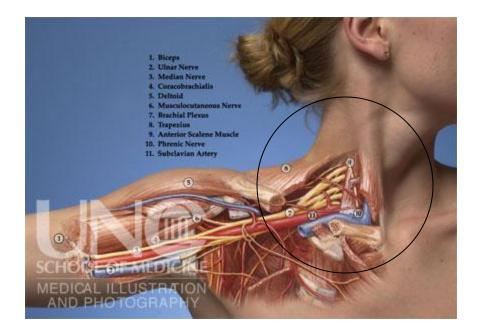

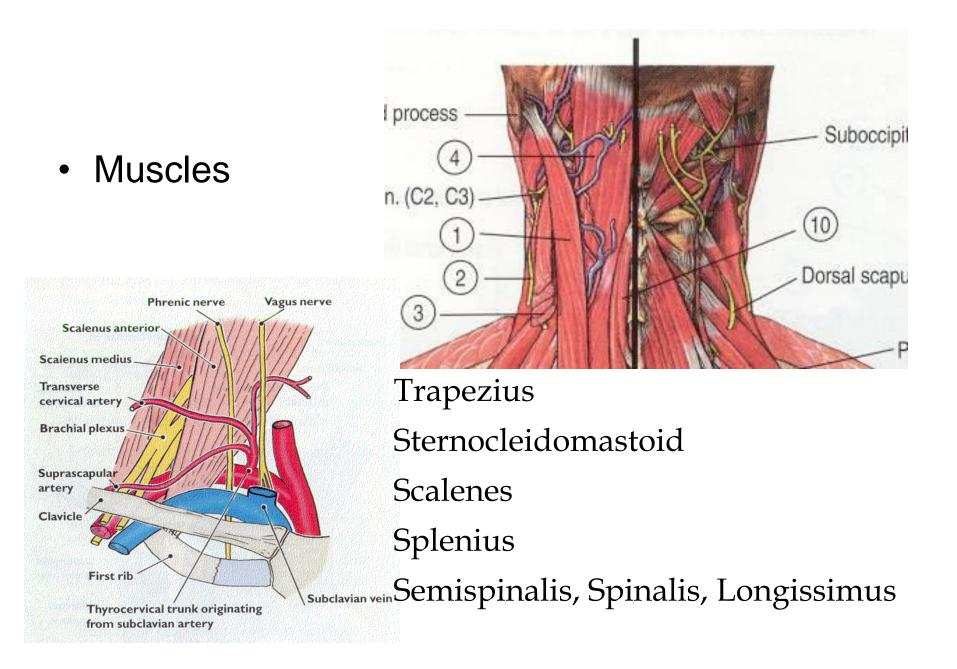

Cervical Injuries

- Fairly uncommon in athletics(6-7%) but greater than 90% of all fatalities are cervical related.
- Cervical injuries are primarily technique related:
 - Spearing
 - Tackling or falling head first.
- Must have an emergency plan:
 - All personnel know roles and equipment use.
 - All unconscious athletes suspect head/neck
 - Always suspect the worse until proven otherwise

Cervical Injuries

- Common MOIs
 - Axial Loading
 - Flexion Force
 - Hyperextension Force
 - Flexion-Rotation Force
 - Hyperextension-Rotation
 - Lateral Flexion



	22 2
Mechanism of injury: "spear' tackling	
Compression fracture of C5 spinous process	
spinous process	



C-Spine Injuries

- Cervical Fracture or Dislocation
 - Weakness or Paralysis
- Cervical Nerve Root Injury
 - Herniated Disc
 - Laceration
 - Cord Shock (Central Cord Syndrome)
 - Hemorrhage
 - Contusion
 - Cervical Stenosis

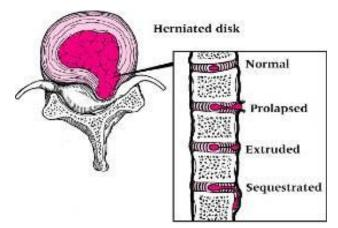

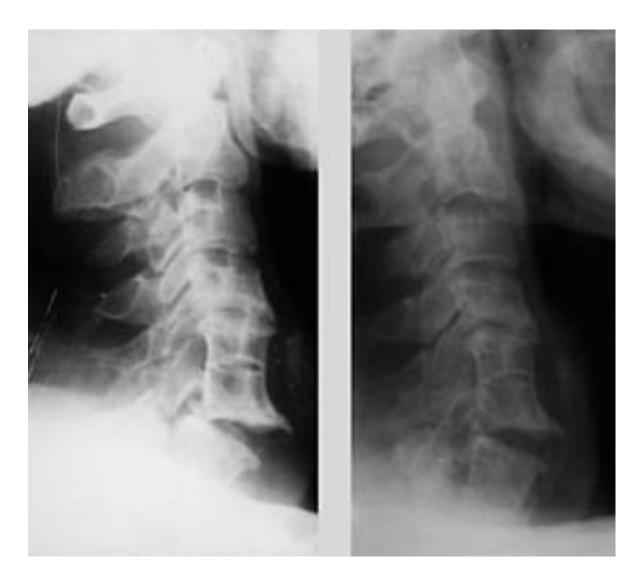

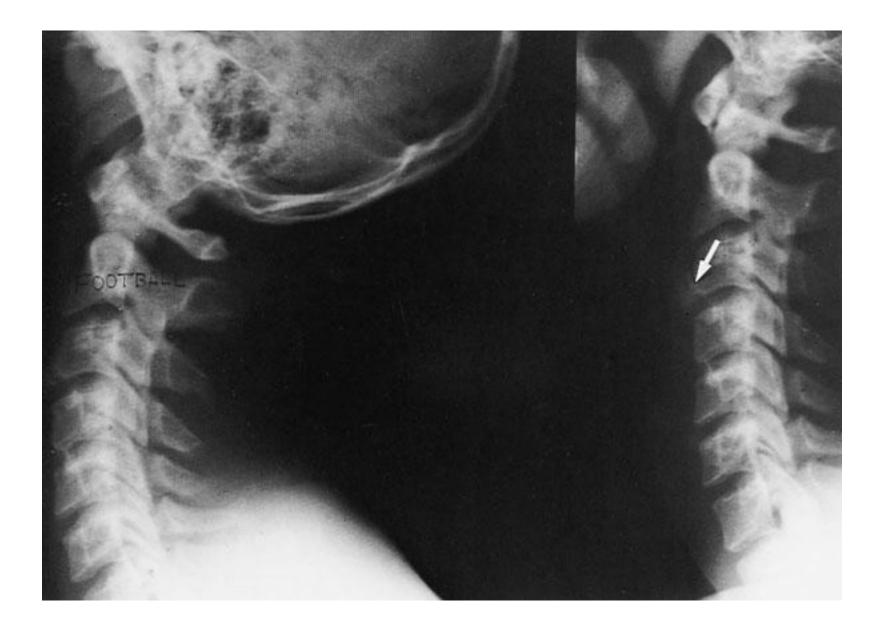

C-Spine/Neck Injuries

- Cervical Strain
 - Active motion most painful
- Cervical Sprain (Whiplash)
 - Passive and active motion painful
- Torticollis (WryNeck)
 Muscle spasm and facet irritation
- Brachial Plexus Stretch or Compression
- Contusions to Throat

Evaluation Techniques

- HOPS
 - History, Observation, Palpation, Special Tests
- Your first priority!
 - Establish the integrity of the spinal cord and nerve roots
 - History and several specific tests provide information

History

History

- Location of pain
- Onset of pain
- Mechanism of injury (etiology)
- Consistency of pain
- Prior history of cervical spine injury

Location of Pain

Localized pain

 Typically indicative of muscular strain, ligamentous sprain, facet joint injury, fracture and/or subluxation or dislocation

Radiating pain

 Heightened risk of likely spinal cord, cervical nerve root and/or brachial plexus injury

Onset of Pain/Mechanism of Injury

Acute onset

Generally associated with one specific mechanism of injury/event

- Chronic or insiduous (unknown) onset
 - Generally related to overuse injuries (accumulative microtrauma) and/or postural abnormalities and deficiencies

Consistency of Pain

 Pain from inflammation (strain, sprain, contusion) generally persists despite changes in cervical spine position

 Pain of mechanical nature (nerve root compression) varies depending upon cervical spine positioning and can be minimized or eliminated

Prior History of Cervical Spine Injury

 Must evaluate for residual symptoms associated with previous injury

 Must appreciate structural changes (scar tissue, etc.) which may predispose individual to current injury and symptoms

Inspection

Inspection

Cervical spine curvature

Position of head relative to shoulders

• Soft tissue symmetry

Level of shoulders

Cervical Spine Curvature

- Normal cervical spine has lordotic curve
- Increased lordotic curve (forward head) indicative of poor posture and muscular weakness or imbalance
- Lessened lordotic curve indicative of muscular spasm/guarding and/or nerve root impingement

Lordotic Curve

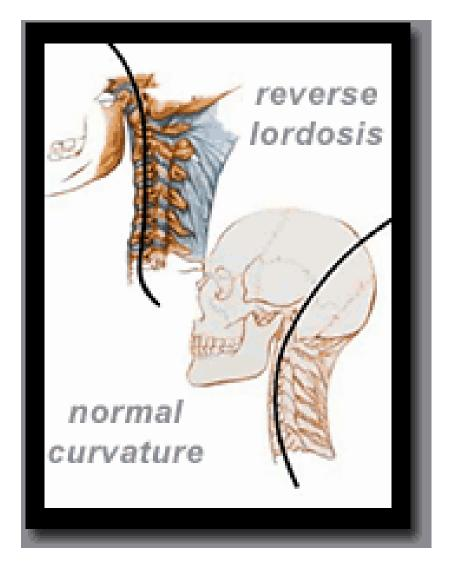

Position of Head Relative to Shoulders

- Head should be seated symmetrically on cervical spine
- Lateral flexion from unilateral spasm of muscles – strain and/or spasm (guarding)
- Rotation from unilateral spasm of sternomastoid muscle – strain and/or spasm (guarding) or torticollis

Torticollis



Soft Tissue Symmetry

- Observe for bilaterally comparable muscle mass, tone and contour
 - Dominant extremity may be hypertrophied vs. non-dominant extremity
 - Excessive tone indicative of possible strain/spasm
 - Atrophy indicative of neurological injury

Level of Shoulders

- Inspect height of:
 - Acromioclavicular (AC) joints
 - Deltoids
 - Clavicles
- Dominant extremity often appears depressed relative to non-dominant extremity

Palpation

Anterior Palpation

- Hyoid bone
 - At level of C3 vertebrae, note movement with swallowing
- Thyroid cartilage
 - At level of C4/C5 vertebrae, also moves with swallowing, protects larynx
 - Aka "Adam's apple"
- Cricoid cartilage
 - At level of C6/C7 vertebrae, point where esophagus and trachea deviate, rings of cartilage

Anterior Palpation

- Sternomastoid
 - Sternum (near SC joint) to mastoid process
- Scalenes
 - Posterior/lateral to sternomastoid muscles
 Difficult to differentiate, palpate collectively
- Carotid artery
 - Primary pulse point
- Lymph nodes
 - Only discernable if enlarged due to illness

Posterior and Lateral Palpation

- Occiput
 - Posterior aspect of skull, many ms. attachments
- Transverse processes
 - Can only palpate C1 transverse processes approx. one finger below mastoid processes
- Spinous processes
 - Flex cervical spine, C7 and T1 are prominent
 - Can palpate C5 and C6, maybe C3 and C4
- Trapezius
 - Upper fibers from occiput and cervical spinous processes to distal clavicle

Special Tests

Special Tests

- Range of motion testing
 - Active
 - Passive
 - Resisted
- Ligamentous/capsular tests
- Neurological tests
 - Brachial plexus evaluation
 - Reflex tests
 - Upper motor neuron lesions

Active Range of Motion

• Best done in sitting or standing

- Flexion touch chin to chest
- Extension look straight above head
- Lateral flexion approximately 45 degrees
- Rotation nose over tip of shoulder

Passive Range of Motion

- Best done laying supine
- Flexion firm end feel
- Extension hard end feel (occiput on cervical spinous processes)
- Lateral flexion firm end feel (stabilize opposite shoulder)
- Rotation firm end feel

Resisted Range of Motion

- Easiest to perform all in seated position stabilize proximally to avoid substitution
- Flexion resistance to forehead
- Extension resistance to occiput
- Lateral flexion resistance to temporal and parietal regions
- Rotation resistance to temporal region or side of face

Ligamentous/Capsular Testing

• No specific named tests for cervical spine

 End feels associated with passive ranges of motion essentially become end points for joint capsule and ligamentous stress tests

Neurological/Vascular Tests

- Brachial plexus evaluation
 - Dermatomes = sensory map
 - Myotomes = motor function
 - Reflex tests
 - Brachial plexus traction test
 - Cervical distraction/compression tests
 - Spurling test
- Upper motor neuron lesions
 - Babinski test
 - Oppenheim test
 - Loss of bowel and/or bladder control
- Vertebral artery test

Brachial Plexus - Dermatomes

All based upon anatomical position

- C5 lateral arm
- C6 lateral forearm, thumb, index finger
- C7 posterior forearm, middle finger
- C8 medial forearm, ring and little fingers
- T1 medial arm

Brachial Plexus - Myotomes

- Minor differences will exist from one resource to another
- C5 shoulder abduction
- C6 elbow flexion or wrist extension
- C7 elbow extension or wrist flexion
- C8 grip strength (shake hands)
- T1 interossei (spread fingers)

Neurological Testing

- Dermatomes
- Reflexes
 - Babinski
 - Oppenheim
 - Biceps
 - Brachioradialis
 - Triceps
- Myotomes

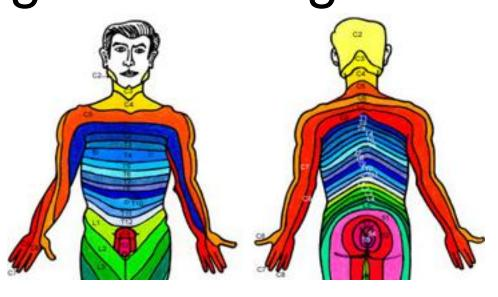

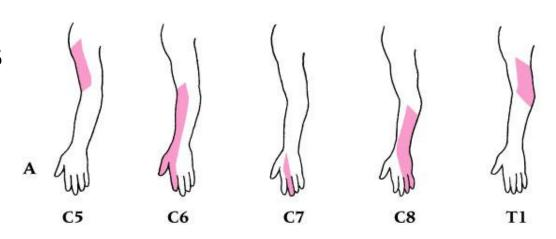

Brachial Plexus – Reflex Tests

 C5 – biceps brachii reflex (anterior arm near antecubital fossa)

C6 – brachioradialis reflex (thumb side of forearm)

 C7 – triceps brachii reflex (at insertion on olecranon process)

Brachial Plexus Traction Test

- Mimics mechanism of injury
- Cervical spine laterally flexed and opposite shoulder is depressed
- Positive if radiating/"burning" pain in upper extremity
 - If traction injury, symptoms noted on side of depressed shoulder
 - If compression injury, symptoms noted in direction of lateral flexion

Cervical Distraction/Compression Tests

- Distraction
 - Patient supine, clinician stabilizes head
 - Passive traction force applied to cervical spine
 - Positive test if neuro symptoms and/or pain reduced with traction force
- Compression
 - Patient sitting, clinician pushes down on top of patient's head
 - Positive test if pain and/or neuro symptoms reproduced in cervical spine and/or upper extremity

Cervical Compression Test



Spurling Test

- Same positioning as cervical compression test
- Instead of linear axial load through top of head, clinician extends and laterally rotates neck with compression to impinge on nerve root/s
- Positive if pain and/or neuro symptoms reproduced in cervical spine and/or upper extremity

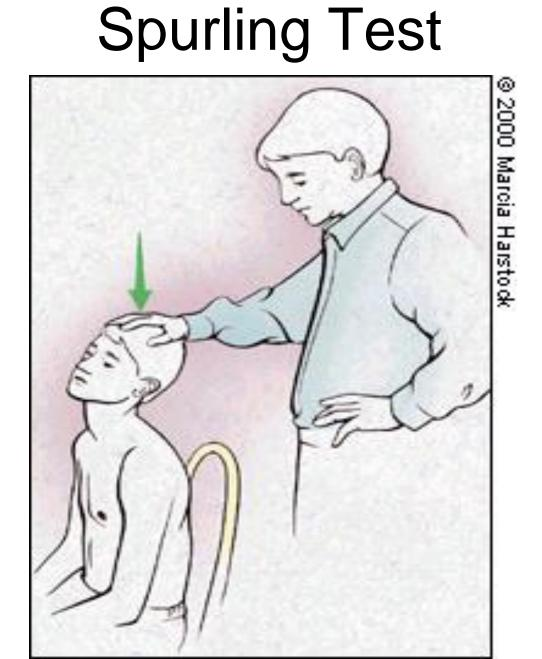

Upper Motor Neuron Lesions

- Symptoms of catastrophic head and/or spinal cord injury associated with trauma
- Babinski test
 - Blunt device stroked along plantar aspect of foot from calcaneus to 1st metatarsal head
 - Positive test if great toe extends and other toes splay
- Oppenheim test
 - Fingernail ran along medial tibial border/crest
 - Positive test if great toe extends and other toes splay

Babinski Test

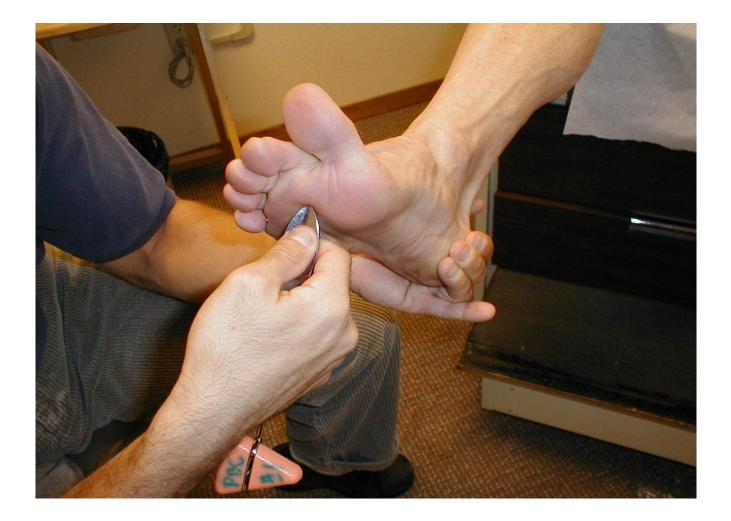

Vertebral Artery Test

- Assesses patency of vertebral artery
- Patient placed supine on table
- Clinician supports head at occiput
- Patients neck passively extended, laterally flexed and then rotate toward laterally flexed side for ~30 seconds
- Positive test if dizziness, confusion, nystagmus, unilateral pupil changes and/or nausea present

Cervical Spine Pathologies

Cervical Spine Injuries

- Acute injuries typically trauma induced and involve excessive movement/s of the spine and injury to related structures
- Chronic conditions result from poor posture, muscle imbalances, decreased flexibility and/or repetitive movement related to activity

Cervical Spine Injuries

- Brachial plexus injuries (stinger/burner)
 Compression or distraction
- Cervical nerve root impingement
 - Degenerative disc changes
 - Acute disc injury
- Sprain/strain syndrome
 Difficult to differentiate
- Vertebral artery impingement

Cervical Injuries

- Brachial Plexus (C5-TI) "burners or stingers"
 - MOI: stretch or compression
 - S/S: burning or stinging neck/arm/hand, muscle weakness, supraclavicular tenderness (Erb's Point), neck pain
 - · chronic: numbness ,tingling, and weakness lasts longer

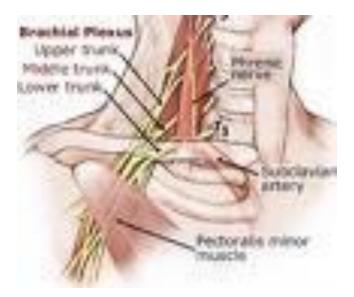

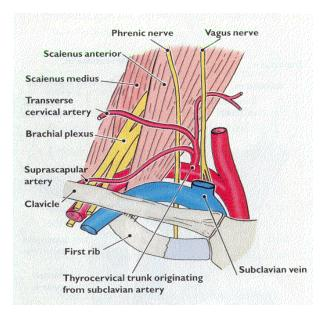

Brachial Plexus Pathology

• Neurological findings!!

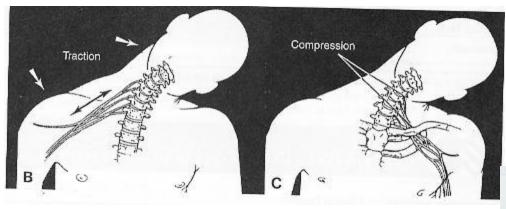

- •Burning, achy pain
- Muscle weakness
- Point tenderness
- Mechanism of Injury

•Brachial Plexus Traction Test

•Tinel's Sign

TESTS:

•Spurling's Test

Cervical Distraction

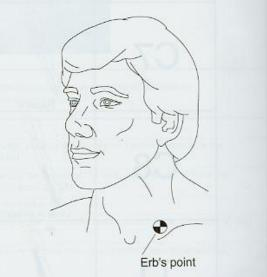

Brachial Plexus Injury

- Compression force nerve roots pinched between adjacent vertebrae
 - Increased risk if spinal stenosis (narrowing of intervertebral foramen) exists
- Distraction force tension or "stretch" force on nerve roots
 - Most common at C5/C6 levels but may involve any cervical nerve root
 - Erb's point 2-3 cm above clavicle anterior to C6 transverse process, most superficial passage of brachial plexus

Erb's Point



Brachial Plexus Injury

- Signs and symptoms
 - Immediate and significant pain
 - "Burning" or radiating pain in upper extremity
 - Dropped shoulder on affected side
 - Myotome and dermatome deficiencies at affected nerve root levels
- Generally, symptoms minimize or resolve quickly
- If recurrent, takes less trauma to induce symptoms and longer for symptoms to diminish

Cervical Nerve Root Impingement

- Disc related conditions
 - Degenerative disc changes
 - Disc herniations most at C5/C6 or C6/C7 levels
 - Often presents with head in position of least compression on affected nerve root/s
 - Similar neuro symptoms to brachial plexus injuries at involved level/s
- Narrowing of intervertebral foramen
 - Exostosis (bone spur)
 - Facet degeneration

Cervical Nerve Root Impingement

- Causes:
 - Spinal stenosis
 - Disc herniations (C5-6 or C6-7) are most common
 - Chronic Muscular Tension/Facet Joint Syndrome
- Pain characteristics:
 - Radiating pain into upper extremity
- Upper quarter screening reveals:
 - Sensory deficits and/or muscle weakness

Sprain/Strain Syndrome

- Since unable to directly palpate facet joints, difficult to differentiate pain/spasm associated with sprain of joint capsule from strain of musculature
- Inflammation from sprain/strain may irritate nerve roots in close anatomical orientation to affected area and produce neuro symptoms
- Severe sprains (dislocations) will present with postural change due to joint disassociation

Cervical Strains and Sprains

- S/S:
 - limited AROM/RROM/PROM,
 - diffuse tenderness,
 - no peripheral pain or paresthesia,
 - normal neurological
- To Board or Not to Board That is the question?

**Criteria for return to play

- Full pain free ROM and strength, Dr. approval

Vertebral Artery Impingment

- Due to anatomic location, may be compromised with same mechanism of injury as brachial plexus/cervical nerve root impingement injuries
- Signs and symptoms
 - Dizziness
 - Confusion
 - Nystagmus

Cervical Disk, Nerve Impingement, or Fracture/Dislocation

- S/S:
 - Abnormal neurological
 - Peripheral pain or paresthesia,
 - <u>specific</u> tenderness
- BOARD them and call 911
- **Criteria for return to play
 - -Full pain free ROM and strength, Dr. approval

Cervical Facet Joint Syndrome

- S/S:
 - limited AROM/RROM/PROM,
 - <u>Achy and intermittent</u> pain relieved by position changes,
 - peripheral pain or paresthesia is unlikely,
 - normal neurological
 - unless chronic and symptoms have developed
 - -**Criteria for return to play Full pain free ROM and strength, Dr. approval

Neck Injuries

- Contusions to Neck
 - MOI: Clotheslining
 - Voice box injury, Tracheal injury
 - Loss of voice, Raspy voice
 - Inability to swallow